



EJCM 2020;8(4):215-216

**DOI:** 10.32596/ejcm.galenos.2020.12.063

# Rastelli Operation with a Custom-made "Valved Conduit" in an ACHD Case

### Prof. Öztekin Oto M.D.

Dokuz Eylül University Faculty of Medicine, Department of Thoracic and Cardiovascular Surgery, İzmir, Turkey

In this video, we are presenting a 36 years old woman applied with extreme cyanosis and short of breath followed with mis-diagnosis of a large interventricular septal defect (VSD) and pulmonary hypertension over the years. Having heard a loud and high-pitched pulmonary stenosis murmur on auscultation as a warning sign, the patient was referred to a pediatric cardiologist instead of her routine adult cardiologist. This time the echocardiography revealed a double outlet right ventricle (DORV) with extremely tight pulmonary stenosis and a large canal VSD which is commonly seen in such cases. We decided to close the large VSD with intracardiac tunnel patch and to supply pulmonary flow with a valved conduit as a Rastelli procedure<sup>(1-5)</sup>. Due to the unavailability of a suitable sized valved conduit during the pandemic, we decided to tailor a custom-made valved conduit mounting size 25 SORIN biologic valve in a 28 mm JOTEC Coated Dacron graft.

The patient could take off cardiopulmonary bypass with positive inotropes and was discharged at two weeks

postoperative. She is in New York Heart Association Functional Classification (NYHA) Class I status at fourth postoperative month after discharge.

Double outlet right ventricle is known as a connatural congenital heart disease in which both aorta and pulmonary trunk originate predominantly or entirely from the right ventricle with pulmonary outflow tract obstruction<sup>(6)</sup>.

According to Anderson Classification both preoperative and preoperative assessments revealed as a Taussig Bing type of DORV associated with sub pulmonary VSD with transposition of great arteries<sup>(6-8)</sup>.

After carefully echocardiographic and angiographic assessment of anatomy we decided biventricular repair with Rastelli procedure since both ventricles seemed as adequate size to reconstruct left ventricle outflow tract and right ventricle outflow tract properly<sup>(1,2,7,8)</sup>.

**Keywords:** Rastelli operation, Adult Taussig-Bing, DORV, Custom-made valved conduit



Address for Correspondence: Prof. Öztekin Oto M.D., Dokuz Eylül University Faculty of Medicine, Department of Thoracic and Cardiovascular Surgery, İzmir, Turkey

e-mail: oztekinoto@oztekinoto.com ORCID: orcid.org/0000-0002-8595-6006

**Received:** 07.12.2020 **Accepted:** 09.12.2020

Cite this article as: Oto Ö. Rastelli Operation with a Custom-made "Valved Conduit" in an ACHD Case. EJCM 2020;8(4):215-216. DOI: 10.32596/ejcm.galenos.2020.12.063





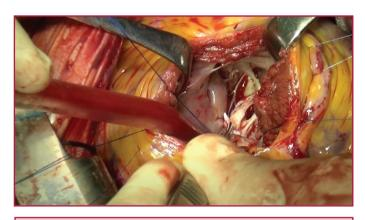

## Video link:

https://www.youtube.com/watch?v= vwqX6queEk&has verified=1

### **Ethics**

**Informed Consent:** Informed consent was obtained from the patient.

Peer-review: Externally peer-reviewed.

**Financial Disclosure:** The author declared that this study received no financial support.

# References

- Beuren A. Differential diagnosis of the Taussig-Bing heart from complete transposition of the great vessels with a posteriorly overriding pulmonary artery. Circulation 1960;21:1071-87.
- Burkhart HM, Thompson JL, Mir A. Commentary: Double-outlet right ventricle: Complex solutions for a complex anomaly. J Thorac Cardiovasc Surg 2020;159:266-67.
- Pang KJ, Meng H, Hu SS, et al. Echocardiographic classification and surgical approaches to double-outlet right ventricle for great arteries arising almost exclusively from the right ventricle. Tex Heart Inst J 2017;44:245-51
- Wu Q, Jin Y, Li H, Zhang M. Surgical treatment for double outlet right ventricle with pulmonary outflow tract obstruction. World J Pediatr Congenit Heart Surg 2016;7:696-99.
- Li S, Ma K, Hu S, et al. Surgical outcomes of 380 patients with double outlet right ventricle who underwent biventricular repair. J Thorac Cardiovasc Surg 2014;148:817-24.
- 6. McCarthy K, Anderson RH, Cook AC. Double outlet right ventricle. Cardiol Young 2001;11:329-44.
- Oladunjoye O, Piekarski B, Baird C, et al. Repair of double outlet right ventricle: Midterm outcomes. J Thorac Cardiovasc Surg 2020;159:254-64.
- 8. Ebadi A, Spicer DE, Backer CL, Fricker FJ, Anderson RH. Double-outlet right ventricle revisited. J Thorac Cardiovasc Surg 2017;154:598-604.